

# A Rare Complication of Post-Partum Preeclampsia

# Jazmyn J. Shaw, Fred E. Kency, MD

Department of Emergency Medicine - University of Mississippi School of Medicine University of Mississippi Medical Center – Jackson, MS



### Introduction

- Postpartum preeclampsia can result in severe long term complications for a new mother.
- It is one of the most feared postpartum medical complications emergency medicine physicians will encounter.
- Progression from HTN to seizures and intracranial hemorrhage is extremely uncommon
- Early recognition of late onset preeclampsia, defined as greater than 48 hours postpartum is crucial in minimizing adverse outcomes

# **CT Images**

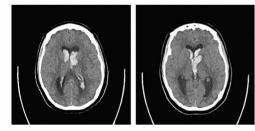

# **Case Description**

- 24 year old female (G1P1) presents to ED on postpartum day 6 with c/o headache x1 day
- Initial BP: 155/86
- Given IV fluids, Toradol, Compazine, and Sumatriptan with no improvement
- CT/CTA head done to rule out subarachnoid hemorrhage was normal
- On reassessment, BP 206/97. Treated with IV Hydralazine. labs drawn and consistent with preeclampsia.
- Consult to Obstetrics/Gynecology to evaluate patient and treatment continued with 6 grams magnesium sulfate and additional IV Hydralazine
- Patient admitted to OB service with improvement in BP and headache relief
- Discharged home on PO Labetalol on hospital day 2 from OB service
- Patient returned 12 hours after discharged to ED. Patient noted by mother to be lethargic with fixed eye deviation
- Intubated on arrival for low GCS. BP prior to intubation 187/89
- CT head revealed left caudate intracerebral hemorrhage with intraventricular extension
- Neurosurgery service immediately placed external ventricular drain (EVD)
- BP treated with nicardipine infusion, and she was admitted to neuroscience intensive care unit (NSICU) for management
- Blood pressure control was achieved in intensive care unit
- Patient had EVD removed on day 4 and was extubated on day 7
- · Discharged home with occupational and physical therapy
- Given significant improvement, in-patient rehab was not recommended
- At 2-month follow up with neurosurgery, on exam, patient with zero deficits from intracerebral hemorrhage

#### **Discussion**

- Delayed postpartum preeclampsia is uncommon, and can cause a diagnostic dilemma for emergency physicians.
- It is often overlooked as a differential diagnosis in postpartum women. Especially those with uncomplicated pre-partum and ante-partum courses, and no prior history of hypertension
- Preeclampsia can consist of many prodromal symptoms including HA, visual changes, right upper quadrant pain, and HTN.
- Preeclampsia in the postpartum period should be considered in any postpartum woman who presents with these symptoms
- If/when this diagnosis is made, aggressive treatment with anti-hypertensives and magnesium sulfate is indicated to minimize progression to eclampsia and possible intracerebral hemorrhage
- In this case, timely placement of EVD as well as aggressive management of the patient's hypertension ultimately resulted in a favorable outcome.