



Casting a "Spell": A Common (But Under-Diagnosed) Cause of Transient Neurological Symptoms





Christiana K. Prucnal, MS-III, RN-BC, BSN, 1,2 Paul S. Jansson, MD, MS^{3,4}

¹ Warren Alpert Medical School of Brown University, ² Massachusetts General Hospital, ³ Brigham and Women's Hospital, ⁴ Harvard Medical School

Introduction - Why This Case

- Transient neurological symptoms ("spells")
 are seen in 20% of patients with cerebral
 amyloid angiopathy, common in the elderly
- Amyloid "spells" can be confused with stroke or TIA and predict symptomatic hemorrhage
- However, management is opposite of TIA:
 discontinue antiplatelets and anticoagulants

Case Presentation

History of Present Illness

- 87 year-old female with visual disturbances, dull headache, and mild confusion
- One day of "unusual shapes and colors" while watching TV in both eyes (even when closed)
- Gradual, moderate-severity retro-orbital headache, unrelieved by acetaminophen
- Difficulty dialing daughter's phone number
- Symptoms now entirely resolved
 Pertinent Past Medical History
- HTN, HLD, VTE (lifelong anticoagulation)
- Chronic posterior vitreous detachment
- Cataracts and suspected glaucoma
 Physical Examination
- Normal Vital Signs
- Neuro: A&O x 3, CN II-XII intact, 5/5 Strength,
 Sensation intact, Finger-to-nose coordinated,
 Mild shuffling gait (baseline)
- Ophtho: Normal visual fields, acuity 20/30, IOP 20mmHg, EOMI, PERRL

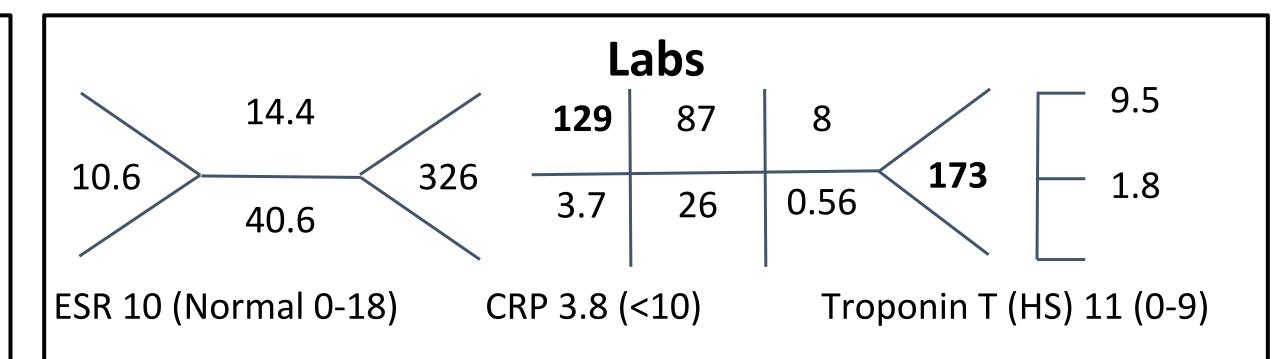

Imaging

Normal CT head (L) and T1 MRI (R) of the brain

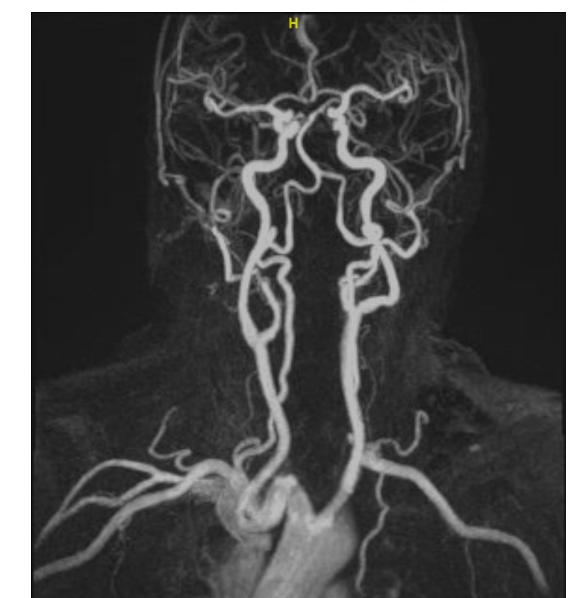

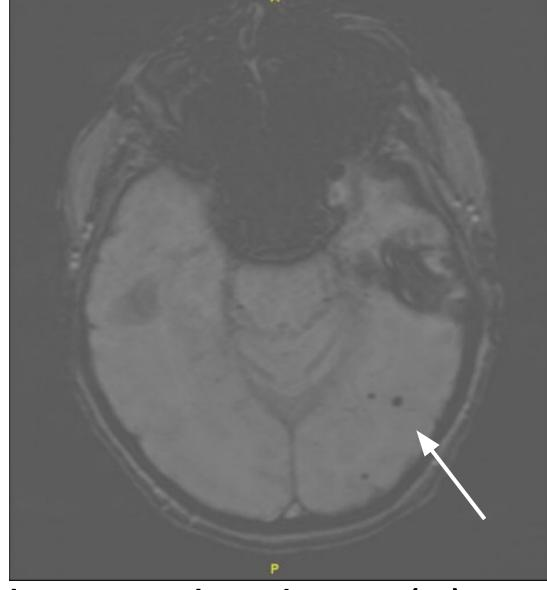

Normal MRA (L). Susceptibility-weighted MRI (R) showing microhemorrhages in the left occipital lobe

Discussion and Teaching Points

- CAA is a relatively common age-related disease (23-57% of elderly on autopsy)
- β-amyloid deposition weakens the walls of cerebral small vessels and intracranial hemorrhage is most common presentation
- Transient neurological symptoms ("amyloid spells") of numbness, weakness, paresthesias or hallucinations can occur
- MRI (gradient echo or susceptibilityweighted) shows focal hemorrhage in cortex corresponding to symptoms
- "Spells" predict symptomatic intracranial hemorrhage and discontinuation of antiplatelets and anticoagulants is traditionally recommended

Conclusion

- Amyloid "spells" are transient neurological symptoms that may mimic TIA
- Management includes discontinuation of anti-platelet and anti-coagulant medications

References

- Greenberg SM, Vonsattel JP, Stakes JW, Gruber M, Finklestein SP. The clinical spectrum of cerebral amyloid angiopathy: presentations without lobar hemorrhage. Neurology. 1993 Oct;43(10):2073–9.
- Cheng A-L, Batool S, McCreary CR, Lauzon ML, Frayne R, Goyal M, et al.
 Susceptibility-weighted imaging is more reliable than T2*-weighted gradient-recalled echo MRI for detecting microbleeds. Stroke. 2013 Oct;44(10):2782–6.
- Coates R, Bell SM, Coley S, Blackburn DJ. Cerebral amyloid angiopathy: amyloid spells and cortical superficial siderosis. Pract Neurol. 2015 Apr;15(2):124–6.
- Charidimou A, Peeters A, Fox Z, Gregoire SM, Vandermeeren Y, Laloux P, et al. Spectrum of transient focal neurological episodes in cerebral amyloid angiopathy: multicentre magnetic resonance imaging cohort study and meta-analysis. Stroke. 2012 Sep;43(9):2324–30